

Pathological studies on chicken infectious anaemia and concurrent infections in layer flocks of Namakkal, Tamil Nadu

SEDENEINUO SUOHU¹✉, G A BALASUBRAMANIAM¹, A ARULMOZHI¹,
T R GOPALAKRISHNAMURTHY² and A RAJA³

Veterinary College and Research Institute, Namakkal, Tamil Nadu 637 002 India

Received: 21 October 2023; Accepted: 24 July 2024



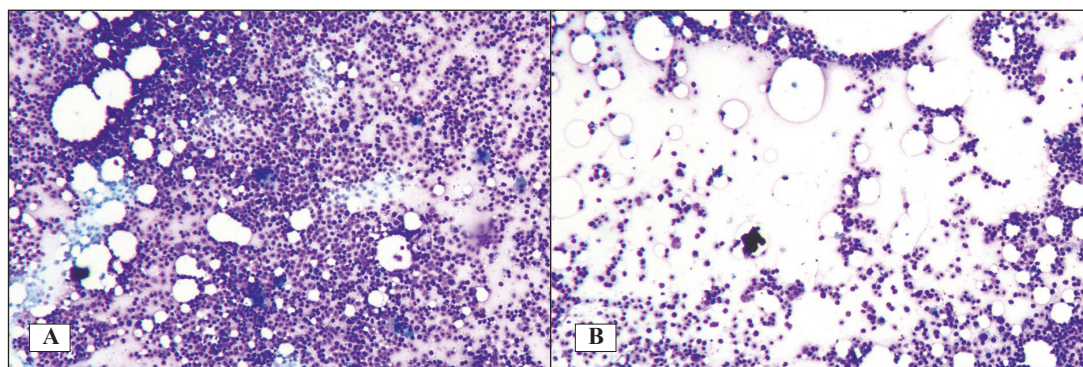

Supplementary Fig. 1. (A) Bone marrow cytology showing densely packed cells (Giemsa $\times 100$); (B) CAV: Bone marrow cytology showing low erythroid and myeloid series (Giemsa $\times 100$).